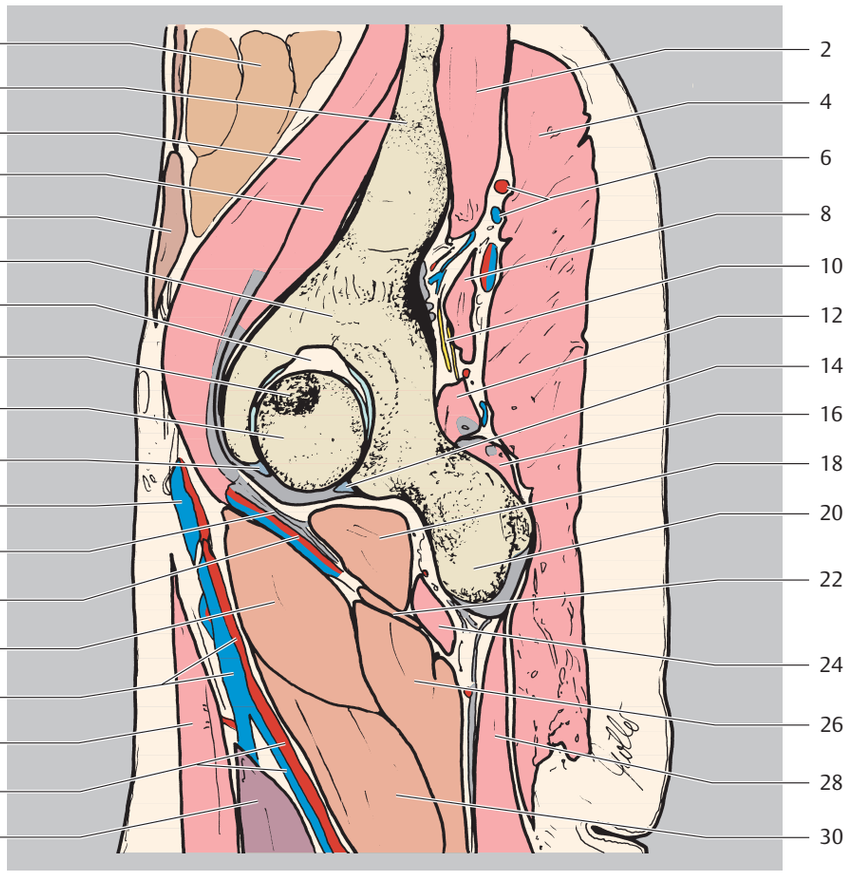
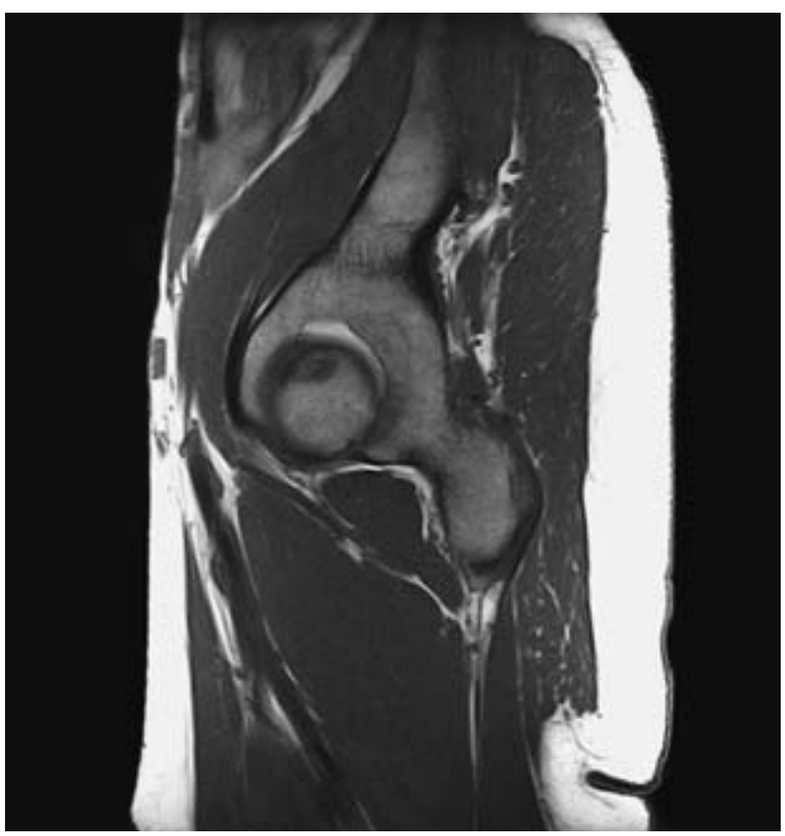
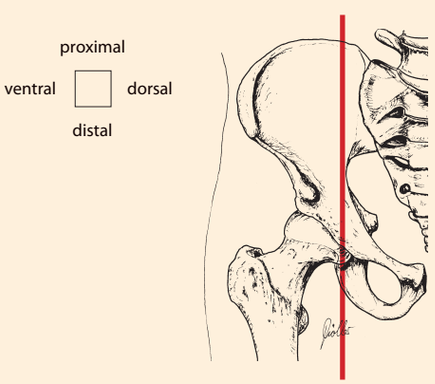


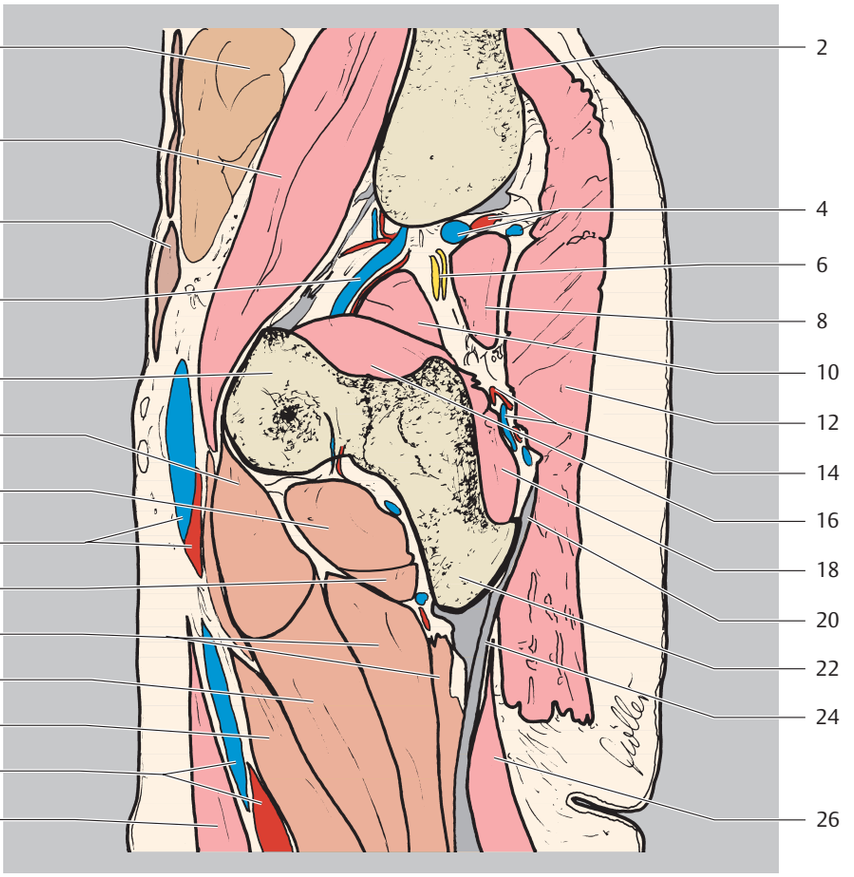
1 Dünndarm
2 M. gluteus medius
3 Os ilium
4 M. gluteus maximus
5 M. psoas
6 A., V. glutea superior + N. gluteussuperior
7 M. iliacus
8 M. piriformis
9 M. rectus abdominis
10 N. ischiadicus
11 Os ilium (Pfannendach)
12 M. gemellus superior
13 Fossa acetabuli
14 Labrum acetabuli inferius
15 Fovea
16 M. gemellus inferior
17 Femur (Caput)
18 M. obturatorius externus
19 Labrum acetabuli superius
20 Os ischii
21 A. + V. circumflexa femoris lateralis
22 M. adductor minimus
23 Lig. ischiofemorale
24 M. quadratus femoris
25 A. circumflexa femoris lateralis
26 M. adductor magnus
27 M. pectineus
28 M. biceps femoris
29 A. + V. femoralis superficialis
30 M. adductor brevis
31 M. sartorius
32 A. + V. profunda femoris
33 M. vastus medialis



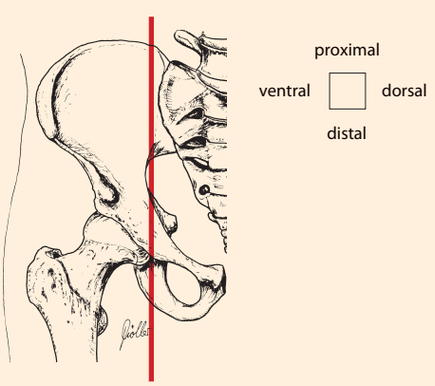


aus: Möller u.a., Atlas der Schnittbildanatomie (ISBN 9783131417718) © 2008 Georg Thieme Verlag KG

1 Dünndarm
2 Os ilium
3 M. iliopsoas
4 A., V. glutea superior + N. gluteus superior
5 M. rectus abdominis
6 N. ischiadicus
7 A. + V. iliaca interna
8 M. piriformis
9 Os ilium (Gelenkpfanne)
10 M. gemellus superior
11 M. pectineus
12 M. gluteus maximus
13 M. obturatorius externus
14 A. + V. glutea inferior
15 A. + V. femoralis
16 M. obturatorius internus
17 M. adductor minimus
18 M. gemellus inferior
19 M. adductor magnus
20 Lig. sacrotuberale
21 M. adductor brevis
22 Tuber ischiadicum
23 M. adductor longus
24 M. biceps femoris (gemeinsame Sehne)
25 A. + V. femoralis (superficialis)
26 M. biceps femoris
27 M. sartorius







aus: Möller u.a., Atlas der Schnittbildanatomie (ISBN 9783131417718) © 2008 Georg Thieme Verlag KG